Index to Volume 21

Author Index

AARO, L. A., JACOBSON, L. J., and SOULE, E. H. Endocervical polyps, 659–665

ALBERT, S. N. *see* PAUL, J. D., JR.

ANDERSON, G. V. *see* KADNER, M. L.

ARMENIA, C. S. "Incompetent internal os" as a cause of late abortion and premature labor, 349–353

AVERETTE, H. E., JR., VIAMONTE, M. I., JR., and FERGUSON, J. H. Lymphangio-adenography as a guide to lymphadenectomy, 682–686

BAIR, J. *see* BOUTSELIS, J. G.

BECK, R. P. *see* GREENING, J. R.

BEDROSIAN, L., and GAMBLE, J. J. Uterine tetany and fetal distress coincidental with administration of sparteine sulfate; Report of a case, 400–402

BEPKO, F. J. *see* O'LEARY, J. A.

BERGMAN, P. Bilateral multiple lutein cysts of the ovary complicating normal pregnancy; Report of a case, 28–29

BERGMAN, H. *see* WALTMAN, R.

BERGQUIST, J. R. *see* LYSYJ, A.

BERNAT, T. S. *see* BULFIN, M. J.

BINDER, S. S. Vaginal trichomoniasis in a 2-month-old child, 354–355

BIRNBERG, C. H., WEXLER, D. J., and GROSS, M. Estimation of ovulation-phase by serial tests of cervical and vaginal glucose, 194–200

BLAUSTEIN, A. Tubal adenocarcinoma coexistent with other genital neoplasms, 62–66

BOGGS, T. R., JR., MOORE, J., FIELDS, H., and ISRAEL, S. L. Early termination of pregnancy in Rh sensitization, 334–338

BONANNO, P. *see* PATTI, A.

BOOTH, R. T. Ovarian tumors in pregnancy, 189–193

BOUTSELIS, J. G., DENEEF, J. C., ULLERY, J. C., and GEORGE, O. T. Histochemical and cytologic observations in the normal human endometrium: I. Histochemical observations in the normal human endometrium, 423–434

BOUTSELIS, J. G., ULLERY, J. C., and BAIR, J. Vaginal metastases following treatment of endometrial carcinoma, 622–626

BOUTSELIS, J. G. *see* DENEEF, J.

BOYSEN, H. Sparteine sulfate and rupture of the uterus; Report of a case, 403–404

BRADBURY, J. T., and GOPLERUD, C. P. Serum chorionic gonadotrophin studies in sensitized Rh-negative patients, 330–333

BRASS, P., KING, W. B., JR., and KREPP, M. W., JR. Lipoid-cell tumor of the ovary; Report of a case, 201–205

BRAUNGARDT, C. D. *see* GONZALEZ-ANGULO, A.

BREEN, J. L., and NEUBECKER, R. D. Malignant teratoma of the ovary; An analysis of 17 cases, 669–681

BRODY, S., and STEVENS, F. L. Combined intra- and extrauterine pregnancy, 129–132

BRUHN, D. F., LANSMAN, H. H., KAVA, H., and ELMALEH, L. R. Progressive pseudohypertrophic muscular dystrophy complicated by pregnancy; Report of a case, 438–440

BRYANS, C. I., JR., SOUTHERLAND, W. L., and ZUSPAN, F. P. Eclampsia; a long-term follow-up study, 701–707

BRZEZINSKI, A. *see* KOREN, Z.

BUCK, C. E., and HENDERSON, P. H., JR. Histopathology and cytopathology of cervical leukoplakia, 279–290

BULFIN, M. S., and BERNAT, T. S. Locked twins with survival of both infants; Report of a case, 387–388

BURT, R. L. Insulin sensitivity in pregnancy: Insulin-primed insulin tolerance, 412–417

BURT, R. L., LEAKE, N. H., and DANNENBURG, W. N. Effect of synthetic oxytocin on plasma nonesterified fatty acids, triglycerides, and blood glucose, 708–712

BYRD, W. E., and GIVEN, F. T. Urinary calculi associated with pregnancy, 238–240

BYSSHE, S. M. *see* NASH, L.

CAILLOUETTE, J. C., and OWEN, H. W. Postpartum spontaneous rupture of an ovarian-artery aneurysm, 510–511

CARPENTER, R. J. Absence of the vagina and cervix with functioning uterus, 495–496

CAVA, J. M. *see* SMITH, C. J.

CAVANAGH, D. *see* LAIUPPA, M. A.

CAVENAUGH, R. L. *see* JESURUN, H.M.

CHABON, I., MANN, R., SEDLIS, A., and WEINGOLD, A. B. Carcinosarcoma of the uterus, 597–602

CHANG, Y. C., and CRAIG, J. M. Vaginal-smear assessment of estrogen activity in endometrial carcinoma, 170–174

CHAPMAN, F. C. *see* GONZALEZ-ANGULO, A.

CHAPPELL, C. C. *see* KAMM, M. L.

CIARAVINO, W. I., and COYLE, W. R., III. Rupture of cesarean-section scar in the puerperium; Report of a case, 187–188

CLYMAN, M. J. New panculdoscope—diagnostic,

Pages 1–144, January; 145–278, February; 279–394, March; 395–522, April; 523–650, May; 651–774, June.

photographic, and operative aspects, 343–348
COYLE, W. R., III *see* CIARAVINO, W. I.
CRAIG, J. M. *see* CHANG, Y. C.
CZACZKES, J. W. *see* SERR, D. M.

DANNENBURG, W. N. *see* BURT, R. L.
DAFTARY, S. N., DAFTARY, V. G., PURANDARE, B. N., and MASANI, K. M. Vulvovaginal moniliasis (candidiasis) in pregnancy, 206–209
DAFTARY, V. G. *see* DAFTARY, S. N.
DAVIDS, A. M. *see* IDELSON, M. G.
DENEEF, J., BOUTSELIS, J. G., and ULLERY, J. C. Histochemical and cytologic observations in the normal human endometrium: II. Cytologic observations, 554–566
DENEEF, J. C. *see* BOUTSELIS, J. G.
DENHAM, S. W. *see* GURELI, N.
DIAMANDOPOULOS, G. T., and HERTIG, A. T. Transmission of leukemia and allied diseases from mother to fetus, 150–154
DIDDLE, A. W. *see* MCPHERSON, H. A., JR.
DOCKERTY, M. B. *see* MALKASIAN, G. D.
DODEK, S. M. *see* PAUL, J. D., JR.
DRISCOLL, S. G. Choriocarcinoma; An "incidental finding" within a term placenta, 96–101

ECKERLING, B., GOLDMAN, J. A., and GANS, B. Intracranial sinus thrombosis, a rare complication of early pregnancy; Report of three cases, 368–371
EICHNER, E. Adenoid cystic carcinoma of the Bartholin gland; Review of the literature and report of a case, 608–613
ELLMAN, J. S. Spontaneous rupture of a branch of the uterine artery in the third trimester of pregnancy, 75–77
ELMALEH, L. R. *see* BRUHN, D. F.

FERGUSON, J. H. *see* AVERETTE, H. E., JR.
FIELDS, H. *see* BOGGS, T. R., JR.
FIENBERG, R. Thecosis; study of diffuse stromal thecosis of the ovary and superficial collagenization with follicular cysts (Stein-Leventhal ovary), 687–700
FOX, E. J., and MEVS, F. F. Simultaneous bilateral tubal pregnancies; Report of 2 cases, 499–501
FRACHTMAN, K. G. Foreign body in the vagina; Report of a case, 257–258
FRAWLEY, T. F. *see* PATTI, A.
FRIEDMAN, E. A., and SACHTLEBEN, M. R. Dysfunctional labor; V. Therapeutic trial of oxytocin in secondary arrest, 13–21
GAHRES, E. E. *see* PAUL, J. D., JR.
GAMBLE, J. J. *see* BEDROSIAN, L.
GANS, B. *see* ECKERLING, B.
GARDNER, W. H. *see* MCPHERSON, H. A., JR.
GARDY, H. H. Dystrophia myotonica in pregnancy; Report of a case, 441–445
GARNET, J. D. Placental transfer of chlorothiazide, 123–125
GEISLER, H. E., and LLOYD, F. P. Pregnancy complicated by invasive pheochromocytoma and neurofibromatosis; Report of a case, 614–617
GEORGE, O. T. *see* BOUTSELIS, J. G.
GIVEN, F. T. *see* BYRD, W. E.
GODDARD, W. B., and KEASLING, H. Pattern of postpartum pain, 750–754
GODDARD, W. B. *see* PITKIN, R. M.
GOLDENBERG, V. E. *see* MCKAY, D. G.
GOLDMAN, J. A. *see* ECKERLING, B.
GOLDSTEIN, D. P., JOHNSON, J. P., and REID, D. E. Management of intrauterine fetal death, 523–529
GONZALEZ-ANGULO, A., KAUFMAN, R. H., BRAUNGARDT, C. D., CHAPMAN, F. C., and HINSHAW, A. J. Adenocarcinoma of thyroid arising in struma ovarii (malignant struma ovarii); Report of two cases and review of the literature, 567–576
GOOD, D. C. *see* NYIRJESY, I.
GOPLERUD, C. P. *see* BRADBURY, J. T.
GRAHAM, J. B. *see* PALOUCEK, F. P.
GRAHAM, S. *see* PALOUCEK, F. P.
GRAVES, L. R., JR. Secondary hematometra; Report of a case, 216–217
GRECO, T. A., and LEVIN, H. M. Relation of cervical findings to fetal maturity, 418–420
GREEN, G. H., and WEST, S. R. Ovarian twin pregnancy; Report of a case, 126–128
GREISS, F. C. Uterine vascular bed; Effect of adrenergic stimulation, 295–301
GREENING, J. R., and BECK, R. P. Torsion of the pregnant uterus; Report of a case, 421–422
GRIFFIN, N. B., and PEERMAN, C. G., JR. Masculinizing adrenal tumor of the ovary, 245–249
GROSECLOSE, E. S. Chiari-Frommel syndrome; Review with report of a case, 372–374
GROSS, M. *see* BIRNBERG, C. H.
GURELI, N., DENHAM, S. W., and ROOT, S. W. Cytologic dysplasia related to busulfan (Myleran) therapy; Report of a case, 466–470

HALEY, M. E. *see* LIN, T. J.
HAMMOND, D. O. Colpocytologic evidence of progesterone production, 308–311
HARDART, F. *see* MCCULLOUGH, C. D.
HARK, B., and SOMMERS, S. C. Endometrial curettage in diagnosis and therapy, 636–638
HASKINS, A. L., and TAUBERT, H. D. Progesterone transportation in blood, 395–399
HEFNER, J. D., HOJA, W. A., and MOORE, W. M., III. Cervical pregnancy; Report of a case, 497–498
HENDERSON, P. H., JR. *see* BUCK, C. E.
HERBST, A. L., and SELENKOW, H. A. Combined antithyroid-thyroid therapy of hyperthyroidism in pregnancy, 543–550
HERTIG, A. T. *see* DIAMANDOPOULOS
HILDEBRANDT, R. J. *see* SLOTNICK, I. J.
HINSHAW, A. J. *see* GONZALEZ-ANGULO, A.
HOFMEISTER, F. J., WOLFGRAM, R. C., and SCHWARTZ, W. R. Significant tissue abnormalities found coincidental to vaginal

hysterectomy and vaginal reconstructive procedures, 603–607
HOJA, W. A. *see* HEFNER, J. D.
HON, E. H. *see* NEWMAN, J. W.
HURLBUTT, F. R., and NELSON, H. B. Primary carcinoma of the uterine tube; Report of twelve new cases, 730–736

IDELSON, M. G., and DAVIDS, A. M. Metastasis of uterine fibroleiomyomata, 78–85
IGLOE, M. C. Evaluation of metronidazole therapy for *Trichomonas vaginalis* vaginitis, 722–725
ISRAEL, S. L. *see* BOGGS, T. R., JR.

JACOBS, W. M. *see* KELLY, W. L.
JACOBSON, L. J. *see* AARO, L. A.
JANOVSKI, N. A. *see* MUNSICK, R. A.
JANOVSKI, N. A. *see* NASH, L.
JANOVSKI, N. A. *see* WEIR, J. H.
JESURUN, H. M., and CAVENAUGH, R. L. Fetus papyraceus; Report of a case, 456–459
JOHNSON, J. P. *see* GOLDSTEIN, D. P.
JONAS, J. Q. A new vaginal speculum, 138–139

KADNER, M. L., and ANDERSON, G. V. Septic abortion with hemoglobinuria and renal insufficiency with special reference to *Clostridium welchii* infection, 86–95
KAISER, I. H. *see* THEURER, D. E.
KALOYERIDES, N. Torsion and gangrene of hydatid of Morgagni; Report of a case, 464–465
KAMM, M. L., WEAVER, J. C., PAGE, E. P., and CHAPPELL, C. C. Acute thyroid storm precipitated by labor; Report of a case, 460–463
KARNAKY, K. J. Improved plastic vaginal-powder applicator, 136–137
KAVA, H. *see* BRUHN, D. F.
KAUFMAN, R. H. *see* GONZALEZ-ANGULO, A.
KEASLING, H. *see* GODDARD, W. B.
KELLY, W. L., and JACOBS, W. M. Effect of ABO incompatibility on Rh isoimmunization, 587–592
KENT, S. W. Retroperitoneal tube and ovary associated with inguinal hernia; Report of a case, 234–237
KING, W. B., JR. *see* BRASS, P.
KLEIN, J. Delayed appearance and rupture of lutein cysts with hydatidiform mole; Report of a case, 30–32
KNAPP, R. C., and WARENSKI, J. C. Clinical evaluation of dysfunctional labor, 627–631
KOREN, Z., ZUCKERMAN, H., and BRZEZINSKI, A. Pregnancy and delivery after forty, 165–169
KORMAN, W. *see* RADMAN, H. M.
KREPP, M. W., JR. *see* BRASS, P.

LAIUPPA, M. A., and CAVANAGH, D. Endometrium in ectopic pregnancy; A study based on 35 patients treated by hysterectomy, 155–164
LANDESMAN, R., and MILLER, M. M. Blood volume changes during the immediate postpartum period, 40–48
LANGER, H. Repeated congenital infection with *Toxoplasma gondii*, 318–329
LANSMAN, H. H. *see* BRUHN, D. F.
LEAKE, N. H. *see* BURT, R. L.
LENTZ, J. W. *see* SHAPIRO, L. H.
LEVIN, H. M. *see* GRECO, T. A.
LIN, T. J., and HALEY, M. E. Supportive therapy in idiopathic thrombocytopenic purpura with menorrhagia; Report of a case, 113–116
LLOYD, F. P. *see* GEISLER, H. E.
LUBASH, G. D., WALLACH, E. E., and SCHERR, L. Eclampsia, abruptio placentae, and acute renal failure; Report of a case with survival, 486–490
LUHMAN, L. A. Effect of intranasal oxytocin on lactation, 713–717
LYON, F. A., SINYKIN, M. B., and MCKELVEY, J. L. Granulosa-cell tumors of the ovary; Review of 23 cases, 67–74
LYSYJ, A., and BERGQUIST, J. R. Pregnancy complicated by sarcoma; Report of two cases, 506–509

MCCULLOUGH, C. D., and HARDART, F. Neuroblastomatous transformation in a benign cystic teratoma, 259–261
MCGOWAN, L. Use of posterior colpotomy in the diagnosis and treatment of pelvic disease, 108–112
MCKAY, D. G., and GOLDENBERG, V. E. Pathogenesis of anatomic changes in experimental toxemia of pregnancy, 651–658
MCKELVEY, J. L. *see* LYON, F. A.
MCPHERSON, H. A., JR., DIDDLE, A. W., GARDNER, W. H., and WILLIAMSON, P. J. Epidermoid carcinoma of cervix, vagina, and vulva; A regional disease, 145–149
MCSWEENEY, D. J. Abortion anticipated by simplified smears, 577–583
MALKASIAN, G. D., JR., PRATT, J. H., and DOCKERTY, M. B.
MANN, R. *see* CHABON, I.
MARCUS, C. M. Ovarian cortical stromal hyperplasia and carcinoma of the endometrium, 175–186
MARKETTO, D. L., JR., and GREADY, T. G. Acute intermittent porphyria in pregnancy; Report of a case, 491–494
MARKETTO, D. L., JR. *see* GREADY, T. G.
MASANI, K. M. *see* DAFTARY, S. N.
MEVS, F. F. *see* FOX, E. J.
MILLER, L. A. *see* SESKI, A. G.
MILLER, M. M. *see* LANDESMAN, R.
MOORE, J. *see* BOGGS, T. R., JR.
MOORE, T. C., and STOUT, F. E. Postpartum adnexal phlegmasia cerulea dolens with adnexal infarction, 584–586
MOORE, W. M., III *see* HEFNER, J. D.
MUNSICK, R. A., and JANOVSKI, N. A. Miniature Brenner tumors in corpora albicantia; Report of 2 cases, 384–386
MUNSICK, R. A., and JANOVSKI, N. A. Russell's bodies in endocervical polyps, 471–476
MUNSICK, R. A. *see* JANOVSKI, N. A.

NASH, L., JANOVSKI, N. A., and BYSSHE, S. M. Localized clostridial chorioamnitis, 481–485

Pages 1–144, January; 145–278, February; 279–394, March; 395–522, April; 523–650, May; 651–774, June.

AUTHOR INDEX

NELSON, H. B. *see* HURLBUTT, F. R.
NEUBECKER, R. D. *see* BREEN, J. L.
NEWMAN, J. W., and HON, E. H. Induction of labor with transbuccal oxytocin, 3–12
NYIRJESY, I., and GOOD, D. C. Postpartum uteroadnexal tuberculosis, 241–244

O'LEARY, J. A., and BEPKO, F. J. Abdominal pregnancy; Report of a case, 250–252
O'NEILL, E. Destructive obstetric operations, 725–729
OTTAWAY, J. P. Ruptured hemorrhagic ovarian cysts during pregnancy; Report of two cases of massive hemoperitoneum, 379–383
OWEN, H. W. *see* CIALLOUETTE, J. C.

PAGE, E. P. *see* KAMM, M. L.
PALOUCEK, F. P., RANDALL, C. L., GRAHAM, J. B., and GRAHAM, S. Cancer and its relation to abnormal vaginal bleeding and radiation, 530–542
PAUL, J. D., JR., GAHRES, E. E., ALBERT, S. N., TERRELL, W. D., JR., and DODEK, S. M. Placenta localization using Cr^{51}-tagged erythrocytes, 33–39
PATTI, A., BONANNO, P., FRAWLEY, T. F., and STEIN, A. A. Gas-phase chromatography in separation and identification of pregnanediol in urine and blood of pregnant women, 302–307
PEARL, M., and PLOTZ, E. J. Supernumerary ovary; Report of a case, 253
PEERMAN, C. G., JR. *see* GRIFFIN, N. B.
PITKIN, R. M., and GODDARD, W. B. Paracervical and uterosacral block in obstetrics—a controlled, double-blind study, 737–744
PLOTZ, E. J. *see* PEARL, M.
POSNER, A. C. *see* POSNER, L. B.
POSNER, L. B., RUBIN, E. J., and POSNER, A. C. Face and brow presentations; a continuing study, 745–749
PRATT, J. H. Operative and postoperative difficulties of vaginal hysterectomy, 220–226
PRATT, J. H. *see* MALKASIAN, G. D.
PRYSTOWSKY, H. *see* SLOTNICK, I. J.
PURANDARE, B. N. *see* DAFTARY, S. N.

RADMAN, H. M., and KORMAN, W. Uterine perforation during dilation and curettage, 210–215
RANDALL, C. L. *see* PALOUCEK, F. P.
REID, D. E. *see* GOLDSTEIN, D. P.
REID, D. J., and VANT, J. R. Ovarian pregnancy; Report of three cases, 450–455
RENNARD, M. *see* ROTHMAN, D.
ROOT, S. W. *see* GURELI, N.
ROSE, D. Congenital bowel invagination into the broad ligament; Report of a case, 218–219
ROTHMAN, D., and RENNARD, M. Myoma-erythrocytosis syndrome; Report of a case, 102–105
RUBIN, E. J. *see* POSNER, L. B.
RUCH, W. A. Intrapartum rupture of suppurative myoma with purulent peritonitis; Report of a case, 593–596

SACHTLEBEN, M. R. *see* FRIEDMAN, E. A.
SCHERR, L. *see* LUBASH, G. D.
SEDLIS, A. *see* CHABON, I.
SEIGER, H. W. New cervical twin tenaculum, 262–263
SELENKOW, H. A. *see* HERBST, A. L.
SERR, D. M., CZACZKES, J. W., and ZUCKERMAN, H. Comparative studies on uric-acid levels in amniotic fluid, fetal blood, and maternal blood, 551–553
SHABANAH, E. H. Treatment of premenstrual tension, 49–54
SESKI, A. G., and MILLER, L. A. Plural pregnancies—the cause of plural problems, 227–233
SHAPIRO, L. H., and LENTZ, J. W. Fluorescent antibody technic in diagnosis of gonorrhea in females, 435–437
SHETTLES, L. B. Recurrent theca lutein cysts, 339–342
SIEGEL, I. Conception control by long-acting progestogens; Preliminary report, 666–668
SINYKIN, M. B. *see* LYON, F. A.
SLOTNICK, I. J., HILDEBRANDT, R. J., and PRYSTOWSKY, H. Microbiology of the female genital tract: IV. Cervical and vaginal flora during pregnancy, 312–317
SMITH, C. J., and CAVA, J. M. Lymphography in cervix cancer; Report of a preliminary study, 22–27
SOMMERS, S. C. *see* HARK, B.
SOULE, E. H. *see* AARO, L. A.
SOUTHERLAND, W. L. *see* BRYANS, C. I., JR.
STAPP, C. C. Relation of hemoglobin values to the incidence and survival of premature infants, 718–721
STEIN, A. A. *see* PATTI, A.
STEVENS, F. L. *see* BRODY, S.
STONE, M. L. *see* WEINBERG, M. S.
STOUT, F. E. *see* MOORE, T. C.
STROMME, W. B. Placenta increta; Report of a case with unusual etiology, 133–135
SWEENEY, W. S., III. Perineal shaves and bladder catheterizations; Necessary and benign, or unnecessary and potentially injurious? 291–294
SZAMBORSKI, J. Mesonephric derivatives in the female genital tract; With special reference to a staining method, 375–378

TAUBERT, H. D. *see* HASKINS, A. L.
TAYLOR, J. M., and WEED, J. C. Adenocarcinoma of the cervix associated with multiple pelvic congenital anomalies; Report of a case, 446–449
TEDESCHI, L. G., and TOY, B. L. Experimental transpulmonary migration of trophoblast, 55–61
TERRELL, W. D., JR., *see* PAUL, J. D., JR.
TETON, J. B., and TREADWELL, N. C. Evaluation of a systemic trichomonacide, 356–362
THEURER, D. E., and KAISER, I. H. Traumatic fetal death without uterine injury; Report of a case, 477–480

Pages 1–144, January; 145–278, February; 279–394, March; 395–522, April; 523–650, May; 651–774, June.

TOY, B. L. *see* TEDESCHI, L. G.
TREADWELL, N. C. *see* TETON, J. B.

ULLERY, J. C. *see* BOUTSELIS, J. G.
ULLERY, J. C. *see* DENEEF, J.

VANT, J. R. *see* REID, D. J.
VIAMONTE, M. I., JR. *see* AVERETTF, H. E., JR.

WALLACH, E. E. *see* LUBASH, G. D.
WALTMAN, R., and BERGMAN, H. Subperitoneal hematoma; Report of a case, 106–107
WARENSKI, J. C. *see* KNAPP, R. C.
WEAVER, J. C. *see* KAMM, M. L.
WEED, J. C. *see* TAYLOR, J. M.
WEINBERG, M. S. and STONE, M. E. Abdominal cystocele repair; Technic and results in 96 cases, 117–122
WEINGOLD, A. B. *see* CHABON, I.
WEIR, J. H., and JANOVSKI, N. A. Paramesonephric lymph-node inclusions—a cause for obstructive uropathy; Report of a case, 363–367
WEST, S. R. *see* GREEN, G. H.
WEXLER, D. J. *see* BIRNBERG, C. H.
WILLIAMS, T. J., and WOODRUFF, J. D. Malignant mixed tumor of the uterine tube; Report of a case, 618–621
WILLIAMSON, P. J. *see* MCPHERSON, H. A.
WOODRUFF, J. D. *see* WILLIAMS, T. J.

ZABRISKIE, J. R. Effect of smoking during pregnancy; Study of 2000 cases, 405–411
ZIEL, H. A., JR. Coexistence of fetus and hydropic swelling of placental villi; Report of a case, 502–505
ZOREN, Z., ZUCKERMAN, H., and BRZEZINSKI, A. Pregnancy and delivery after forty, 165–169
ZUCKERMAN, H. *see* KOREN, Z.
ZUCKERMAN, H. *see* SERR, D. M.
ZUSPAN, F. P. *see* BRYANS, C. I., JR.

Subject and Title Index

Abdominal cystocele repair: Technic and results in 96 cases, by M. S. WEINBERG and M. L. STONE, 117–122
Abdominal pregnancy: Report of a case, by J. A. O'LEARY and F. J. BEPKO, 250–252
ABO incompatibility, effect on Rh isoimmunization, 587–592
Abortion anticipated by simplified smears, by D. J. MCSWEENEY, 577–583
Abortion
  in combined intra- and extrauterine pregnancy, 129–132
  "incompetent internal os," 349–353
  intracranial sinus thrombosis, 368–371
  septic
    caused by *Clostridium welchii* organism, 86–95
    complicated by hemolysis and renal insufficiency, 86–96
Abruptio placentae, 486
Absence of the vagina and cervix with functioning uterus, by R. J. CARPENTER, 495–496
Acute intermittent porphyria in pregnancy; Report of a case, by D. L. MARKETTO and T. G. GREADY, 491–494
Acute thyroid storm precipitated by labor; Report of a case, by M. L. KAMM *et al.*, 460–463
Adenocarcinoma of the cervix associated with multiple pelvic congenital anomalies; Report of a case, by J. M. TAYLOR and J. C. WEED, 446–449
Adenocarcinoma of thyroid arising in struma ovarii (malignant struma ovarii); Report of two cases and review of the literature, by A. GONZALEZ-ANGULO *et al.*, 567–576
Adenoid cystic carcinoma of the bartholin gland; Review of the literature and report of a case, by E. EICHNER, 608–613
Adnexal phlegmasia cerulea dolens, 584–586
Adrenergic stimulation, 295–301
After office hours, 277–278, 392–394, 514–519, 646–647
Amniotic fluid, uric-acid levels, 551–553
Anesthesia, paracervical and uterosacral block, 737–744
Antithyroid-thyroid therapy, in pregnancy, 543–550

Bartholin gland, 608–613
Bilateral multiple lutein cysts of the ovary complicating normal pregnancy; Report of a case, by P. BERGMAN, 28–29
Birth control, progestogens as ovulation inhibitors, 666–668
Bleeding
  see also Hemorrhage
  puerperal hematoma, 106–107
  vaginal, relationship to cancer, 530–542
Blood, progesterone transportation, 395–399
Blood volume changes during the immediate postpartum period, by R. LANDESMAN and M. M. MILLER, 40–48
Book reviews, 141–144, 273–276, 520–522, 762
Bowel invagination, 218–219
Busulfan (1, 4-dimethanesulfonoxybutane-myleran), 466

Calculi, urinary, in pregnancy, 238–240
Cancer *see specific types*
Cancer and its relation to abnormal vaginal bleeding and radiation, by F. P. PALOUCEK *et al.*, 530–542
Candidiasis, 206
Carcinoma
  adenocarcinoma
    associated with pelvic anomalies, 446–449
    coexistent, 62–66
    of the thyroid, 567–576
  adenoid cystic, Bartholin gland, 608–613
  cervix uteri

Pages 1–144, January; 145–278, February; 279–394, March; 395–522, April; 523–650, May; 651–774, June.

abnormal bleeding and radiation, 530–542
lymphangiography in diagnosis, 22–27
incidence of stromal hyperplasia, 175–186
endometrial
vaginal-smear assessment of estrogen activity, 170–174
followed by vaginal metastases, 622–626
progesterone indicator, 308–311
uterine tube, 730–736
Carcinosarcoma of the uterus, by I. CHABON *et al.*, 597–602
Catheterization, 291–294
Cervical pregnancy; Report of a case, by J. D. HEFNER *et al.*, 497–498
Cervix uteri
see also Carcinoma, cervix uteri
absence with functioning uterus, 495–496
cyclic variations of glucose, 194–200
histopathology and cytopathology of leukoplakia, 279–290
as index of fetal maturity, 418–420
improved powder applicator, 136–137
new twin tenaculum, 262–263
perforation during dilatation and curettage, 210–215
in pregnancy, microbiology, 312–317
Cesarean section
ruptured scar in the puerperium, 187–188
Chiari-Frommel syndrome; Review with report of a case, by E. S. GROSECLOSE 372–374
Chlorothiazide, placental transfer, 123–125
Choriocarcinoma, 55–61
within a term placenta, 96–101
Clinical evaluation of dysfunctional labor, by R. C. KNAPP and J. C. WARENSKI, 627–631
Clostridium welchii, 86–95
Coexistence of fetus and hydropic swelling of placental villi; Report of a case, by H. A. ZIEL, JR., 502–505
Colpocytologic evidence of progesterone production, by D. O. HAMMOND, 308–311
Colpotomy, posterior, 108–111
Combined antithyroid-thyroid therapy of hyperthyroidism in pregnancy, by A. L. HERBST and H. A. SELENKOW, 543–550
Combined intra- and extrauterine pregnancy, by S. BRODY and F. L. STEVENS, 129–132
Comparative studies on uric-acid levels in amniotic fluid, fetal blood, and maternal blood, by D. M. SERR *et al.*, 551–553
Conception control by long-acting progestogens; Preliminary report, by I. SIEGEL, 666–663
Congenital bowel invagination into the broad ligament: Report of a case, D. ROSE, 218–219
Contraception *see* Birth control
Curettage, in diagnosis, 636–638
Cystocele, abdominal, 117–122
Cysts
carcinoma of Bartholin gland, 608–613
dermoid neuroblastomatous transformation, 259–261
lutein
appearance after evacuation of uterus, 30–32
theca lutein, 339–342
miniature Brenner tumors, 384–386
ovarian
hemorrhage during pregnancy, 379–383
lipoid-cell, 201–205
masculinizing adrenal, 245–249
in pregnancy, 28–29, 189–193
Stein-Leventhal ovary, 687–700
Cytologic dysplasia related to busulfan (Myleran) therapy; Report of a case, by N. GURELI *et al.*, 466–470

Delayed appearance and rupture of lutein cysts with hydatidiform mole; Report of a case, by J. KLEIN, 30–32
Destructive obstetric operations, by E. O'NEILL, 725–729
Diuretics in eclampsia, 486–490
Dysfunctional labor: V. Therapeutic trial of oxytocin in secondary arrest, by E. A. FRIEDMAN and M. R. SACHTLEBEN, 13–21
Dystrophia myotonica in pregnancy; Report of a case, by H. H. GARDY, 441–445

Early termination of pregnancy in Rh sensitization, by T. R. BOGGS, JR. *et al.*, 334–338
Eclampsia, 486–490
Eclampsia, abruptio placentae, and acute renal failure; Report of a case with survival, by G. D. LUBASH *et al.*, 486–490
Eclampsia; a long-term follow-up study, by C. I. BRYANS, JR. *et al.*, 701–707
Editorials, 391, 512–513, 648–650, 759–761
Effect of ABO incompatibility on Rh isoimmunization, by W. L. KELLY and W. M. JACOBS, 587–592
Effect of cigaret smoking during pregnancy; Study of 2000 cases, by J. R. ZABRISKIE, 405–411
Effect of intranasal oxytocin on lactation, by L. A. LUHMAN, 713–717
Effect of synthetic oxytocin on plasma nonesterified fatty acids, triglycerides, and blood glucose, by R. L. BURT *et al.*, 708–712
Endocervical polyps, by L. A. ARRO, L. J. JACOBSON and E. H. SOULE, 659–665
Endometrial curettage—in diagnosis and therapy, by B. HARK and S. C. SOMMERS, 636–638
Endometrium
cytology, 554–566
histochemical and cytologic observations, 423–434
Endometrium in ectopic pregnancy: Study based on 35 patients treated by hysterectomy, by M. A. LAIUPPA and D. CAVANAGH, 155–163
Erythrocytes, CR^{51}-tagged, in placental localization, 33–39
Estimation of ovulation phase by serial tests of cervical and vaginal glucose, by C. H. BIRNBERG *et al.*, 194–200
Estrogens, role in the pathogenesis of carcinoma, 170–174
Evaluation of a systemic trichomonacide, by J. B. TETON and N. C. TREADWELL, 356–362
Evaluation of metronidazole therapy for *Trichomonas vaginalis* vaginitis, by M. C. IGLOE, 722–724

Pages 1–144, January; 145–278, February; 279–394, March; 395–522, April; 523–650, May; 651–774, June.

Experimental transpulmonary migration of trophoblast, by L. G. TEDESCHI and B. L. TOY, 55–61
Face and brow presentations; A continuing study, by L. B. POSNER *et al.*, 745–749
Fetus
  abruptio placentae, 486–490
  blood uric-acid levels, 551–553
  destructive obstetric operations, 725–729
  hydropic swelling of placental villi, 502–505
  intrauterine death, 523-529
    traumatic 470–488
  maturity determined by cervical findings, 418–420
  sparteine sulfate administration, 400–402
  transmission of human hematopoietic malignant neoplasms by mother, 150–154
Fetus papyraceus; Report of a case, by H. M. JESURUN and R. L. CAVENAUGH, 456–459
Fluorescent antibody technic in diagnosis of gonorrhea in females, by L. H. SHAPIRO and J. W. LENTZ, 435–437
Foreign body in the vagina: Report of a case, by K. G. FRACHTMAN, 257–258

Gas-phase chromatography in separation and identification of pregnanediol in urine and blood of pregnant women, by A. PATTI *et al.*, 302–307
Genitalia, mesonephric derivatives, 375–378
Gonorrhea, diagnosis, 435–437
Granulosa-cell tumors of the ovary; Review of 23 cases, by F. A. LYON *et al.*, 67–74

Hematoma, retroperitoneal, 106–107
Hematometra, secondary, 216–217
Hemoglobin values, 718–721
Hemoglobinuria, 86–95
Hemorrhage
  see also Bleeding
  control of menorrhagia in idiopathic thrombocytopenic purpura, 113–116
  ovarian-artery aneurysm, 510–511
Hernia, congenital inguinal, 234–237
Histochemical and cytologic observations in the normal human endometrium: I. Histochemical observations in the normal human endometrium, by J. G. BOUTSELIS *et al.*, 423–434
Histochemical and cytologic observations in the normal human endometrium: II. Cytologic observations, by J. C. DENEEF *et al.*, 554–566
Histopathology and cytopathology of cervical leukoplakia, by C. E. BUCK and P. H. HENDERSON, JR., 279–290
Hydatid of Morgagni, 464–465
Hydatidiform mole, 30
Hydropic swelling of placental villi, 502–505
Hyperthyroidism, 460
  in pregnancy, 543–550
Hysterectomy, 220–226
  incidentally found tissue abnormalities, 603–607

Improved plastic vaginal powder applicator, by K. J. KARNAKY, 136–137
"Incompetent internal os" as a cause of late abortion and premature labor, by C. S. ARMENIA, 349–353
Induction of labor with transbuccal oxytocic, by J. W. NEWMAN and E. H. HON, 3–12
Infant
  hydropic erythroblastotic, 330–333, 334
  premature, relation of hemoglobin values, 718–721
  vaginal trichomoniasis, 354–355
Infarction, adnexal, 584–586
Insulin sensitivity in pregnancy; Insulin-primed insulin tolerance, by R. L. BURT, 412–417
Intracranial sinus thrombosis, a rare complication of early pregnancy; Report of three cases, by B. ECKERLING *et al.*, 368–371
Intrapartum rupture of suppurative myoma with purulent peritonitis; Report of a case, by W. A. RUCH, 593–596

Labor
  see also Pregnancy
  dysfunctional, 13–21, 627–631
  face and brow presentations, 745–749
  induction with transbuccal oxytocic, 3–12
  precipitating acute thyroid storm, 460–463
  premature, "incompetent internal os," 349–353
Lactation, effect of intranasal oxytocin, 713–717
Letters to the editor, 140, 389–390
Leukemia, chronic myelocytic, busulfan therapy, 466–470
Leukoplakia, cervical, 279–290
Lipoid-cell tumor of the ovary: Report of a case, by P. BRASS, W. B. KING, JR., and M. W. KREPP, JR., 201–205
Localized clostridial chorioamnionitis, by L. NASH *et al.*, 481–485
Lymphadenectomy, 682–686
Lymphangio-adenography as a guide to lymphadenectomy, by H. E. AVERETTE, JR., M. I. VIAMONTE, JR. and J. H. FERGUSON, 682–686
Lymphography in cervix cancer; Report of a preliminary study, by C. J. SMITH and J. M. CAVA, 22–27

Malignant mixed mesenchymal tumor of the uterine tube; Report of a case, by T. J. WILLIAMS and J. D. WOODRUFF, 618–621
Malignant teratoma of the ovary; an analysis of 17 cases, by J. L. BREEN and R. D. NEUBECKER, 669–681
Management of intrauterine fetal death, by D. F. GOLDSTEIN *et al.*, 523–529
Masculinizing adrenal tumor of the ovary, by N. B. GRIFFIN and C. G. PEERMAN, JR., 245–249
Menorrhagia, 113–116
Menstruation, cyclic variations of glucose, 194–200
Mesonephric derivatives in the female genital tract: with special reference to a staining method, by J. SZAMBORSKI, 375–378
Metastasis of uterine fibroleiomyomata, by M. G. IDELSON and A. M. DAVIDS, 78–85
Metastases, vaginal, 622–626
Metronidazole, 722–724

Pages 1–144, January; 145–278, February; 279–394, March; 395–522, April; 523–650, May; 651–774, June.

Microbiology of the female genital tract: IV. Cervical and vaginal flora during pregnancy, by I. J. SLOTNICK *et al.*, 312–317
Miniature Brenner tumors in corpora albicantia; Report of 2 cases, by R. A. MUNSICK and N. A. JANOVSKI, 384–386
Monilia vaginitis *see* Vaginitis
Myoma-erythrocytosis syndrome: Report of a case, by D. ROTHMAN and M. RENNARD, 102–105
Myoma, suppurative, 593–596

Neoplasms, hematopoietic malignant, transmission from mother to fetus, 150–154
Neuroblastomatous transformation in a benign cystic teratoma, by C. D. MCCULLOUGH and F. HARDART, 259–261
Neurofibromatosis, in pregnancy, 614–617
New cervical twin tenaculum, by H. W. SEIGER, 262–263
New panculdoscope—diagnostic, photographic, and operative aspects, by M. J. CLYMAN, 343–348
New vaginal speculum, by J. Q. JONAS, 138–139

Operative and postoperative difficulties of vaginal hysterectomy, by J. H. PRATT, 220–226
Ovarian-artery aneurysm rupture, 510–511
Ovarian cortical stromal hyperplasia and carcinoma of the endometrium, by C. C. MARCUS, 175–186
Ovarian pregnancy; Report of three cases, by D. W. J. REID and J. R. VANT, 450–455
Ovarian tumors in pregnancy, by R. T. BOOTH, 189–193
Ovarian twin pregnancy: Report of a case, by G. H. GREEN and S. R. WEST, 126–128
Ovaries
  bilateral theca lutein cysts, 339–342
  granulosa-cell tumors, 67–74
  hemorrhagic cysts during pregnancy, 379–383
  lipoid-cell cysts, 201–205
  lutein cysts complicating pregnancy, 28–29
  malignant struma ovarii, 567–576
  malignant teratoma, 669–681
  miniature Brenner tumors in, 384–386
  primary ovarian pregnancy, 632–635
  retroperitoneal, in inguinal hernia, 234–237
  supernumerary, 253–256
  thecosis, 687–700
  virilizing adrenal tumor, 245–249
Oxytocin
  intranasal, effect on lactation, 713–717
  synthetic (Syntocinon), 708–712
  therapeutic trial in secondary arrest, 13–21
  transbuccal, 3–12

Papyraceus, of fetus in utero, 456–459
Paracervical and uterosacral block in obstetrics—a controlled, double-blind study, by R. M. PITKIN and W. B. GODDARD, 737–744
Paramesonephric lymph-node inclusions—a cause for obstructive uropathy; Report of a case, by J. H. WEIR and N. A. JANOVSKI, 363–367
Pathogenesis of anatomic changes in experimental toxemia of pregnancy, by D. G. MCKAY and V. E. GOLDENBERG, 651–658
Pattern of postpartum pain, by W. B. GODDARD and H. KEASLING, 750–754
Pelvis
  congenital anomalies associated with adenocarcinoma, 446–449
  use of posterior colpotomy, 108–111
Perineal shaves and bladder catheterizations; Necessary and benign, or unnecessary and potentially injurious? by W. J. SWEENEY, III, 291–294
Peritonitis, purulent, 593–596
Pheochromocytoma, invasive, 614–617
Placenta
  anatomic changes in experimental toxemia, 651–658
  choriocarcinoma findings in, 96–101
Placenta increta: Report of a case with unusual etiology, by W. B. STROMME, 133–135
Placenta localization using CR^{51}-tagged erythrocytes, by J. D. PAUL, JR., E. E. GAHRES, S. N. ALBERT, W. D. TERRELL, JR., and S. M. DODEK, 33–39
Placental transfer of chlorothiazide, by J. D. GARNET, 123–125
Plural pregnancies—the cause of plural problems, by A. G. SESKI and L. A. MILLER, 227–233
Polycythemia, 102–105
Polyps, endocervical, 471–476
Porphyria, in pregnancy, 491–494
Postpartum adnexal phlegmasia cerulea dolens with adnexal infarction, by T. C. MOORE and F. E. STOUT, 584–586
Postpartum spontaneous rupture of an ovarian-artery aneurysm, by J. C. CAILLOUETTE and H. W. OWEN, 510–511
Postpartum uteroadnexal tuberculosis, by I. NYIRJESY and D. C. GOOD, 241–244
Pregnancy
  abruptio placentae, 486–490
  acute renal failure, 486–490
  bilateral theca lutein cysts, 339–342
  blood uric-acid levels, 551–553
  blood volume changes, 40–48
  blue phlebitis, 584–586
  clostridial chorioamnionitis, 481–485
  congenital toxoplasma infection, 318–329
  dystrophia myotonica, 441–445
  eclampsia, 486–490, 701–707
  ectopic
    abdominal, 250–252
    bilateral simultaneous, 499–501
    cervical, 497–498
    combined intra- and extrauterine, 129–132
    endometrium in, 155–163
    ovarian, 450–455
    ovarian twin, 126–128
  effects of Syntocinon, 708–712
    primary ovarian, 632–635
  genital-tract microbiology, 312–317
  hematometra, 216–217
  heterotopic, 129–132
  hydropic swelling of placental villi, 502–505

Pages 1–144, January; 145–278, February; 279–394, March; 395–522, April; 523–650, May; 651–774, June.

hyperthyroidism, 543–550
insulin sensitivity, 412–417
intracranial sinus thrombosis, 368–371
intrapartum myoma rupture, 593–596
intraperitoneal hemorrhage, 75–77
intrauterine death, 523–529
invasive pheochromocytoma, 614–617
locked twins, 387–388
lutein cysts, 28–29
  appearing after evacuation of the uterus, 30–32
multiple, 227–233
neurofibromatosis, 614–617
ovarian tumors, 189–193
porphyria, 491–494
postpartum pain, 750–754
postpartum uteroadnexal tuberculosis, 241–244
pregnanediol in urine and blood, 302–307
pseudohypertrophic muscular dystrophy, 438–440
pulmonary embolism, 55–61
Rh sensitization
  ABO incompatibility, 587–592
  early termination, 334–338
  serum chorionic gonadotrophin levels, 330–333
Ruptured cesarean scar, 187–188
ruptured ovarian cysts, 379–383
sarcoma, 506–509
smoking effects, 405–411
torsion of the uterus, 421–422
transmission of malignant neoplasms to fetus, 150–154
traumatic fetal death, 477–480
toxemia, 651–658
unstable, 557–583
urinary calculi, 238–240
vulvovaginal moniliasis, 206–209
Pregnancy and delivery after forty, by Z. KOREN, H. ZUCKERMAN, and A. BRZEZINSKI, 165–169
Pregnancy complicated by invasive pheochromocytoma and neurofibromatosis; Report of a case, by H. E. GEISLER and F. P. LLOYD, 614–617
Pregnancy complicated by sarcoma; Report of two cases, by A. LYSYJ and J. R. BERGQUIST, 506–509
Pregnanediol, in pregnancy, 302–307
Premenstrual tension, 49–54
Primary carcinoma of the uterine tube; Report of twelve new cases, by F. R. HURLBUTT and H. B. NELSON, 730–736
Primary ovarian pregnancy; Report of two cases, by G. D. MALKASIAN *et al.*, 632–635
Progesterone indicator, 308–311
Progesterone transportation in blood, by A. L. HASKINS and H. D. TAUBERT, 395–399
Progressive pseudohypertrophic muscular dystrophy complicated by pregnancy; Report of a case, by D. F. BRUHN *et al.*, 438–440

Radiation, pelvic, 530–542
Recurrent theca lutein cysts, by L. B. SHETTLES, 339–342
Relation of cervical findings to fetal maturity, by T. A. GRECO and H. M. LEVIN, 418–420
Relation of hemoglobin values to the incidence and survival of premature infants, by C. S. STAPP, 718–721
Renal insufficiency, 86–95
Repeated congenital infection with toxoplasma gondii, by H. LANGER, 318–329
Retroperitoneal tube and ovary associated with inguinal hernia; Report of a case, by S. W. KENT, 234–237
Rh isoimmunization, effect of ABO incompatibility, 587–592
Rh sensitization
  in pregnancy
    ABO incompatibility, 587–592
    early termination, 334–338
    serum chorionic gonadotrophin levels, 330–333
Rupture of cesarean-section scar in the puerperium; Report of a case, by W. I. CIARAVINO, and W. R. COYLE, III, 187–188
Ruptured hemorrhagic ovarian cysts during pregnancy; Report of two cases of massive hemoperitoneum, by J. P. OTTAWAY, 379–383
Russell's bodies in endocervical polyps, by R. A. MUNSICK and N. A. JANOVSKI, 471–476

Sarcoma, in pregnancy, 506–509
Secondary hematometra: Report of a case, by L. R. GRAVES, JR., 216–217
Septic abortion with hemoglobinuria and renal insufficiency with special reference to *Clostridium welchii*, by M. L. KADNER and G. V. ANDERSON, 86–95
Serum chorionic gonadotrophin studies in sensitized Rh-negative patients, by J. T. BRADBURY and C. P. GOPLERUD, 330–333
Significant tissue abnormalities found coincidental to vaginal hysterectomy and vaginal reconstructive procedures, by F. J. HOFMEISTER, *et al.*, 603–607
Simultaneous bilateral tubal pregnancies; Report of 2 cases, by E. J. FOX and F. F. MEVS, 499–501
Sparteine sulfate and rupture of the uterus; Report of a case, by H. BOYSEN, 403–404
Spontaneous rupture of a branch of the uterine artery in the third trimester of pregnancy, by J. S. ELLMAN, 75–77
Struma ovarii, malignant, 567–576
Subperitoneal hematoma: Report of a case by R. WALTMAN and H. BERGMAN, 106–107
Supernumerary ovary: Report of a case, by M. PEARL and E. J. PLOTZ, 253–256
Supportive therapy in idiopathic thrombocytopenic purpura with menorrhagia: Report of a case, by T. J. LIN and M. E. HALEY, 113–116
Systemic trichomonacide, 356–362

Thecosis; A study of diffuse stromal thecosis of the ovary and superficial collagenization with follicular cysts (Stein-Leventhal ovary), by R. FIENBERG, 687–700
Thrombocytopenic purpura, supportive therapy, 113–115
Thyroid, adenocarcinoma arising in struma ovarii, 567–576

Pages 1–144, January; 145–278, February; 279–394, March; 395–522, April; 523–650, May; 651–774, June.

Torsion and gangrene of hydatid of Morgagni; Report of a case, by N. KALOYERIDES, 464–465

Torsion of the pregnant uterus; Report of a case, by J. R. GREENING and R. P. BECK, 421–422

Toxemia
  experimental, anatomic changes, 651–658
  in pregnancy, 651–658

Toxoplasma gondii, 318–329

Transmission of leukemia and allied diseases from mother to fetus, by G. T. DIAMANDOPOULOS and A. T. HERTIG, 150–154

Traumatic fetal death without uterine injury; Report of a case, by D. E. THEURER and I. H. KAISER, 477–480

Treatment of premenstrual tension, by E. H. SHABANAH, 49–54

Trophoblasts, transpulmonary migration, 55–61

Tubal adenocarcinoma coexistent with other genital neoplasms, by A. BLAUSTEIN, 62–66

Tuberculosis
  genital, 241–244
  uteroadnexal, 241–244

Tumors
  see also Cysts
  endocervical, 659–665
  granulosa-cell of the ovaries, 67–74
  tubal mesenchymal, 618–621

Twins, 227–233
  bilateral tubal, 499–501
  locked, 387–388
  ovarian, 126–128

Uric-acid levels, in pregnancy, 551–553

Urinary calculi associated with pregnancy, by W. E. BYRD and F. T. GIVEN, 238–240

Uropathy, obstructive, 363–367

Use of posterior colpotomy in the diagnosis and treatment of pelvic disease, by L. MCGOWAN, 108–112

Uterine perforation during dilatation and curettage, by H. M. RADMAN and W. KORMAN, 210–215

Uterine tetany and fetal distress coincidental with administration of sparteine sulfate: Report of a case, by L. BEDROSIAN and J. J. GAMBLE, 400–402

Uterine tubes
  adenocarcinoma coexistent with other genital neoplasms, 62–66
  carcinoma, 730–736
  malignant mixed mesenchymal tumor, 618–621

Uterine vascular bed; Effect of adrenergic stimulation, by F. C. GREISS, 295–301

Uterus
  in absence of vagina and cervix, 495–496
  carcinosarcoma, 597–602
  cytology, 554–566
  fibroleiomyomata with lymphatic metastases, 78–85
  intrapartum myoma rupture, 593–596
  myomatous, 102–105
  perforation, 210–215
  in pregnancy
    ruptured cesarean-section scar, 187–188
    torsion, 421–422
    traumatic fetal death, 477–480
  vascular bed, effect of adrenergic stimulation, 295–301

Vagina
  absence with functioning uterus, 495–496
  carcinoma, 530–542
  difficulties following hysterectomy, 220–226
  foreign body in, 257–258
  glucose cyclic variations, 194–200
  improved powder applicator, 136–137
  new speculum, 138–139
  in pregnancy, microbiology, 312–317
  tissue abnormalities found due to hysterectomy, 603–607

Vaginal metastases following treatment of endometrial carcinoma, by J. G. BOUTSELIS, *et al.*, 622–626

Vaginal-smear assessment of estrogen activity in endometrial carcinoma, by Y. C. CHANG and J. M. CRAIG, 170–174

Vaginal trichomoniasis in a 2-month-old child, by S. S. BINDER, 354–355

Vaginitis
  metronidazole as treatment, 356–362
  metronidazole therapy, 722–724
  moniliasis in pregnancy, 206–209
  in 2-month-old child, 354–355

Vulvovaginal moniliasis (candidiasis) in pregnancy, by S. N. DAFTARY, *et al.*, 206–209

Pages 1–144, January; 145–278, February; 279–394, March; 395–522, April; 523–650, May; 651–774, June.

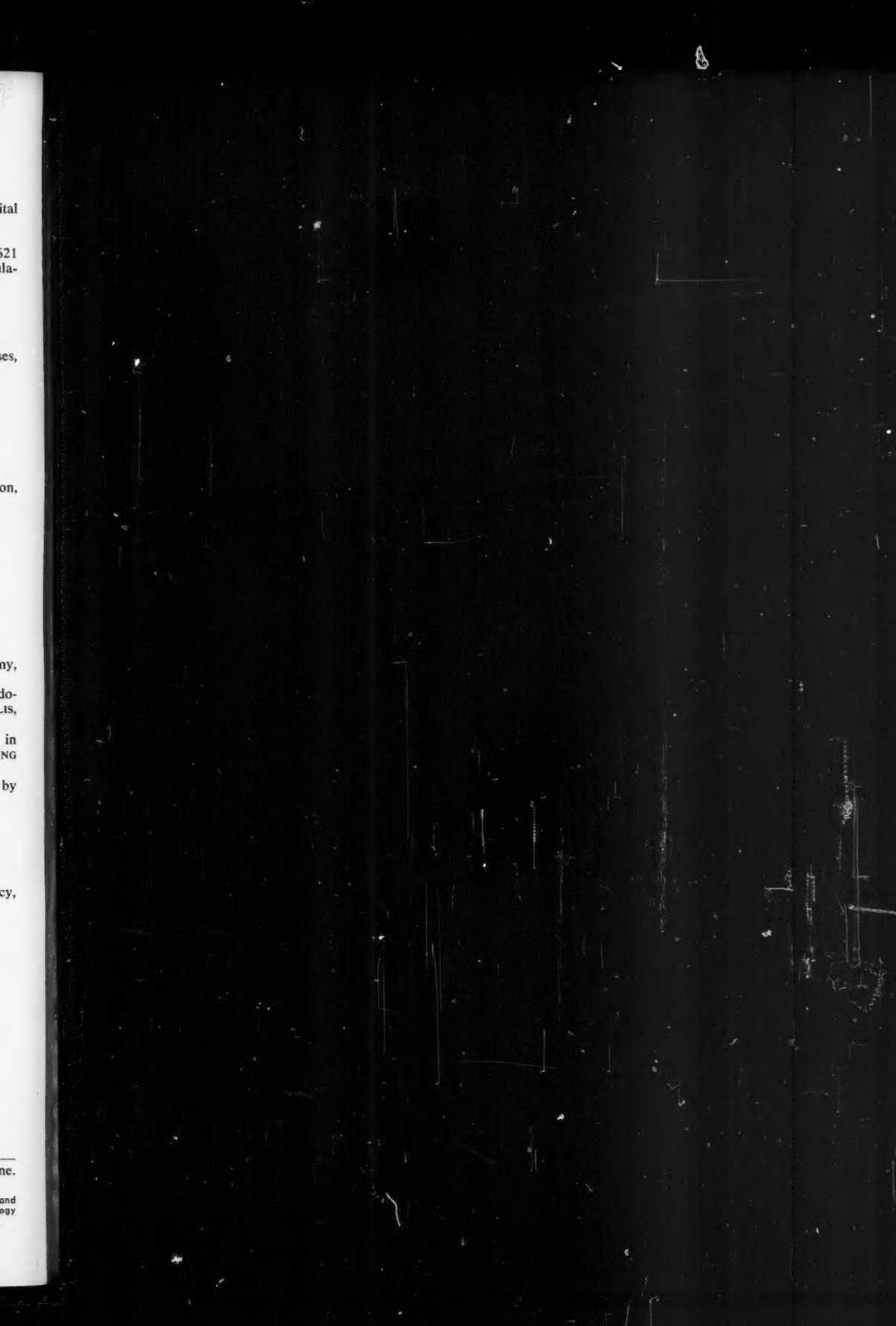

64 60A C 21

Contents

JANUARY

Thanks, R. A. R. — THE ASSOCIATE EDITORS — 1
Induction of Labor with Transbuccal Oxytocin — J. W. NEWMAN *and* EDWARD H. HON — 3
Dysfunctional Labor: V. Therapeutic trial of oxytocin in secondary arrest — EMANUEL A. FRIEDMAN *and* MARLENE R. SACHTLEBEN — 13
Lymphography in Cervix Cancer: Report of a preliminary study — CHARLES J. SMITH *and* JOSE M. CAVA — 22
Bilateral Multiple Lutein Cysts of the Ovary Complicating Normal Pregnancy: Report of a case — PER BERGMAN — 28
Delayed Appearance and Rupture of Lutein Cysts with Hydatidiform Mole: Report of a case — JOSEPH KLEIN — 30
Placenta Localization Using Cr^{51}-tagged Erythrocytes — JOHN D. PAUL, JR., EDWARD E. GAHRES, SOLOMON N. ALBERT, W. DANDRIDGE TERRELL, JR., *and* SAMUEL M. DODEK — 33
Blood Volume Changes During the Immediate Postpartum Period — ROBERT LANDESMAN *and* MARGARET M. MILLER — 40
Treatment of Premenstrual Tension — E. H. SHABANAH — 49
Experimental Transpulmonary Migration of Trophoblast — L. G. TEDESCHI *and* B. L. TOY — 55
Tubal Adenocarcinoma Coexistent with Other Genital Neoplasms — ANCEL BLAUSTEIN — 62
Granulosa-cell Tumors of the Ovary: Review of 23 cases — FRED A. LYON, MELVIN B. SINYKIN, *and* JOHN L. MC KELVEY — 67
Spontaneous Rupture of a Branch of the Uterine Artery in the Third Trimester of Pregnancy — JESSE S. ELLMAN — 75
Metastasis of Uterine Fibroleiomyomata — MALCOLM G. IDELSON *and* ARTHUR M. DAVIDS — 78
Septic Abortion with Hemoglobinuria and Renal Insufficiency with Special Reference to *Clostridium welchii* Infection — MARSHALL L. KADNER *and* GAIL V. ANDERSON — 86
Choriocarcinoma: An "Incidental Finding" Within a Term Placenta — SHIRLEY G. DRISCOLL — 96
Myoma–Erythrocytosis Syndrome: Report of a case — DAVID ROTHMAN *and* MARVIN RENNARD — 102
Subperitoneal Hematoma: Report of a case — RICHARD WALTMAN *and* HAROLD BERGMAN — 106
Use of Posterior Colpotomy in the Diagnosis and Treatment of Pelvic Disease — LARRY MC GOWAN — 108
Supportive Therapy in Idiopathic Thrombocytopenic Purpura with Menorrhagia: Report of a case — T. J. LIN *and* MELVIN E. HALEY — 113
Abdominal Cystocele Repair: Technic and results in 96 cases — MILTON S. WEINBERG *and* MARTIN L. STONE — 117
Placental Transfer of Chlorothiazide — JAMES D. GARNET — 123
Ovarian Twin Pregnancy: Report of a case — G. H. GREEN *and* S. R. WEST — 126
Combined Intra- and Extrauterine Pregnancy — SIMON BRODY *and* FRANCIS L. STEVENS — 129
Placenta Increta: Report of a case with unusual etiology — WILLIAM B. STROMME — 133
Improved Plastic Vaginal-powder Applicator — KARL JOHN KARNAKY — 136
A New Vaginal Speculum — JOSEPH Q. JONAS — 138
Letters — 140
Book Reviews — 141

FEBRUARY

Epidermoid Carcinoma of Cervix, Vagina, and Vulva: A Regional Disease — HERBERT A. MC PHERSON, JR., A. W. DIDDLE, WILLIAM H. GARDNER, *and* PERRY J. WILLIAMSON — 145
Transmission of Leukemia and Allied Diseases from Mother to Fetus — GEORGE TH. DIAMANDOPOULOS *and* ARTHUR T. HERTIG — 150
The Endometrium in Ectopic Pregnancy: A study based on 35 patients treated by hysterectomy — MICHAEL A. LAIUPPA *and* DENIS CAVANAGH — 155
Pregnancy and Delivery after Forty — Z. KOREN, H. ZUCKERMAN, *and* A. BRZEZINSKI — 165
Vaginal-smear Assessment of Estrogen Activity in Endometrial Carcinoma — YOUNG C. CHANG *and* JOHN M. CRAIG — 170
Ovarian Cortical Stromal Hyperplasia and Carcinoma of the Endometrium — CYRIL M. MARCUS — 175
Rupture of Cesarean-Section Scar in the Puerperium: Report of a case — WILLIAM I. CIARAVINO *and* WILLIAM R. COYLE, III — 187
Ovarian Tumors in Pregnancy — R. T. BOOTH — 189

CONTENTS

Estimation of Ovulation Phase by Serial Tests of Cervical and Vaginal Glucose
CHARLES H. BIRNBERG, DAVID J. WEXLER, *and* MILTON GROSS 194
Lipoid-Cell Tumor of the Ovary: Report of a case
PHILLIP BRASS, W. BRADLEY KING, JR., *and* MARTIN W. KREPP, JR. 201
Vulvovaginal Moniliasis (Candidiasis) in Pregnancy
SHIRISH N. DAFTARY, VINOD G. DAFTARY, B. N. PURANDARE, *and* K. M. MASANI 206
Uterine Perforation During Dilatation and Curettage
H. MELVIN RADMAN *and* WILLIAM KORMAN 210
Secondary Hematometra: Report of a case LESTER R. GRAVES, JR. 216
Congenital Bowel Invagination into the Broad Ligament: Report of a case DAVID ROSE 218
Operative and Postoperative Difficulties of Vaginal Hysterectomy JOSEPH H. PRATT 220
Plural Pregnancies—the Cause of Plural Problems A. G. SESKI *and* L. A. MILLER 227
Retroperitoneal Tube and Ovary Associated with Inguinal Hernia: Report of a case
STANLEY W. KENT 234
Urinary Calculi Associated with Pregnancy WILLIAM E. BYRD *and* FRED T. GIVEN 238
Postpartum Uteroadnexal Tuberculosis I. NYIRJESY *and* D. C. GOOD 241
Masculinizing Adrenal Tumor of the Ovary
NEWTON B. GRIFFIN *and* C. GORDON PEERMAN, JR. 245
Abdominal Pregnancy: Report of a case JAMES A. O'LEARY *and* FRANK J. BEPKO 250
Supernumerary Ovary: Report of a case M. PEARL *and* E. J. PLOTZ 253
Foreign Body in the Vagina: Report of a case KURT G. FRACHTMAN 257
Neuroblastomatous Transformation in a Benign Cystic Teratoma
CHARLES D. MC CULLOUGH *and* FRANK HARDART 259
New Cervical Twin Tenaculum H. W. SEIGER 262
Abstracts: Forums on Current Investigation 264
Book Reviews 273
After Office Hours: Males Have Babies Too GEORGE SCHAEFER 277

MARCH

The Histopathology and Cytopathology of Cervical Leukoplakia
CHARLES E. BUCK *and* PHILLIP H. HENDERSON, JR. 279
Perineal Shaves and Bladder Catheterizations: Necessary and Benign, or Unnecessary and Potentially Injurious? WILLIAM J. SWEENEY, III 291
The Uterine Vascular Bed: Effect of Adrenergic Stimulation FRANK C. GREISS 295
Gas-Phase Chromatography in Separation and Identification of Pregnanediol in Urine and Blood of Pregnant Women
ANNE PATTI, PHILIP BONANNO, THOMAS F. FRAWLEY, *and* ARTHUR A. STEIN 302
Colpocytologic Evidence of Progesterone Production DANIEL O. HAMMOND 308
Microbiology of the Female Genital Tract: IV. Cervical and vaginal flora during pregnancy I. J. SLOTNICK, R. J. HILDEBRANDT, *and* H. PRYSTOWSKY 312
Repeated Congenital Infection with Toxoplasma Gondii HEINRICH LANGER 318
Serum Chorionic Gonadotrophin Studies in Sensitized Rh-Negative Patients
JAMES T. BRADBURY *and* CLIFFORD P. GOPLERUD 330
Early Termination of Pregnancy in Rh Sensitization
THOMAS R. BOGGS, JR., JOHN MOORE, HARRY FIELDS, *and* S. LEON ISRAEL 334
Recurrent Theca Lutein Cysts LANDRUM B. SHETTLES 339
A New Panculdoscope—Diagnostic, Photographic, and Operative Aspects
MARTIN J. CLYMAN 343
The "Incompetent Internal Os" as a Cause of Late Abortion and Premature Labor
CARMELO S. ARMENIA 349
Vaginal Trichomoniasis in a 2-month-old Child SAMUEL S. BINDER 354
Evaluation of a Systemic Trichomonacide JOSEPH B. TETON *and* NANCY C. TREADWELL 356
Paramesonephric Lymph-node Inclusions—A Cause for Obstructive Uropathy: Report of a case JAMES H. WEIR *and* N. A. JANOVSKI 363
Intracranial Sinus Thrombosis, a Rare Complication of Early Pregnancy: Report of three cases BENJAMIN ECKERLING, JACK A. GOLDMAN, *and* B. GANS 368
Chiari-Frommel Syndrome: A review with report of a case EUGENE S. GROSECLOSE 372
Mesonephric Derivatives in the Female Genital Tract: With special reference to a staining method JOZEF SZAMBORSKI 375
Ruptured Hemorrhagic Ovarian Cysts During Pregnancy: Report of two cases of massive hemoperitoneum JOHN P. OTTAWAY 379
Miniature Brenner Tumors in Corpora Albicantia: Report of 2 cases
ROBERT A. MUNSICK *and* N. A. JANOVSKI 384
Locked Twins with Survival of Both Infants: Report of a case
MATTHEW J. BULFIN *and* THOMAS S. BERNAT 387
Letters 389
Editorial DAVID WEINMAN 391
After Office Hours: Public Health Nurse in Modern Obstetrics HELEN W. BELLHOUSE 392

CONTENTS

APRIL

Progesterone Transportation in Blood — ARTHUR L. HASKINS *and* HANS D. TAUBERT — 395
Uterine Tetany and Fetal Distress Coincidental with Administration of Sparteine Sulfate: Report of a case — LEVON BEDROSIAN *and* JOHN J. GAMBLE — 400
Sparteine Sulfate and Rupture of the Uterus: Report of a case — HARRY BOYSEN — 403
Effect of Cigaret Smoking During Pregnancy: Study of 2000 cases — JAY R. ZABRISKIE — 405
Insulin Sensitivity in Pregnancy: Insulin-primed insulin tolerance — RICHARD L. BURT — 412
The Relation of Cervical Findings to Fetal Maturity — TOBY A. GRECO *and* HARVEY M. LEVIN — 418
Torsion of the Pregnant Uterus: Report of a case — J. R. GREENING *and* R. P. BECK — 421
Histochemical and Cytologic Observations in the Normal Human Endometrium: I. Histochemical observations in the normal human endometrium — JOHN G. BOUTSELIS, JACOBA C. DE NEEF, JOHN C. ULLERY, *and* OVERDO T. GEORGE — 423
Fluorescent Antibody Technic in Diagnosis of Gonorrhea in Females — LEONARD H. SHAPIRO *and* JOHN W. LENTZ — 435
Progressive Pseudohypertrophic Muscular Dystrophy Complicated by Pregnancy: Report of a case — DONALD F. BRUHN, HENRY H. LANSMAN, HARRY KAVA, *and* LEONARD R. ELMALEH — 438
Dystrophia Myotonica in Pregnancy: Report of a case — HARVEY H. GARDY — 441
Adenocarcinoma of the Cervix Associated with Multiple Pelvic Congenital Anomalies: Report of a case — JOHN M. TAYLOR *and* JOHN C. WEED — 446
Ovarian Pregnancy: Report of three cases — DAVID J. REID *and* J. ROSS VANT — 450
Fetus Papyraceus: Report of a case — HAROLD M. JESURUN *and* ROBERT L. CAVENAUGH — 456
Acute Thyroid Storm Precipitated by Labor: Report of a case — MICHAEL L. KAMM, JOHN C. WEAVER, EMERY P. PAGE, *and* CLIFFORD C. CHAPPELL — 460
Torsion and Gangrene of Hydatid of Morgagni: Report of a case — NICHOLAS KALOYERIDES — 464
Cytologic Dysplasia Related to Busulfan (Myleran) Therapy: Report of a case — NECDET GURELI, S. W. DENHAM, *and* S. W. ROOT — 466
Russell's Bodies in Endocervical Polyps — ROBERT A. MUNSICK *and* N. A. JANOVSKI — 471
Traumatic Fetal Death Without Uterine Injury: Report of a case — D. E. THEURER *and* I. H. KAISER — 477
Localized Clostridial Chorioamnionitis — LILLIAN NASH, N. A. JANOVSKI, *and* STANLEY M. BYSSHE — 481
Eclampsia, Abruptio Placentae, and Acute Renal Failure: Report of a case with survival — GLENN D. LUBASH, EDWARD E. WALLACH, *and* LAWRENCE SCHERR — 486
Acute Intermittent Porphyria in Pregnancy: Report of a case — DON L. MARKETTO, JR., *and* T. G. GREADY — 491
Absence of the Vagina and Cervix with Functioning Uterus — ROBERT J. CARPENTER — 495
Cervical Pregnancy: Report of a case — JAMES D. HEFNER, WITOLD A. HOJA, *and* WALTER M. MOORE, III — 497
Simultaneous Bilateral Tubal Pregnancies: Report of 2 cases — EDWARD J. FOX *and* FRITZ F. MEVS — 499
Coexistence of Fetus and Hydropic Swelling of Placental Villi: Report of a case — HERMANN A. ZIEL, JR. — 502
Pregnancy Complicated by Sarcoma: Report of two cases — ANATOL LYSYJ *and* JAMES R. BERGQUIST — 506
Postpartum Spontaneous Rupture of an Ovarian-artery Aneurysm — JAMES C. CAILLOUETTE *and* HOWARD W. OWEN — 510
Editorial: A Drug on the Market — HAROLD A. KAMINETZKY — 512
After Office Hours: The Fall of the Queen of Heaven — H. B. ATLEE — 514
Book Reviews — 520

MAY

Management of Intrauterine Fetal Death — D. P. GOLDSTEIN, J. P. JOHNSON, *and* D. E. REID — 523
Cancer and its Relation to Abnormal Vaginal Bleeding and Radiation — FRANK P. PALOUCEK, CLYDE L. RANDALL, JOHN B. GRAHAM, *and* SAXON GRAHAM — 530
Combined Antithyroid–Thyroid Therapy of Hyperthyroidism in Pregnancy — ARTHUR L. HERBST *and* HERBERT A. SELENKOW — 543
Comparative Studies on Uric-acid Levels in Amniotic Fluid, Fetal Blood, and Maternal Blood — D. M. SERR, J. W. CZACZKES, *and* H. ZUCKERMAN — 551
Histochemical and Cytologic Observations in the Normal Human Endometrium: II. Cytologic observations — JACOBA DE NEEF, JOHN G. BOUTSELIS, *and* JOHN C. ULLERY — 554
Adenocarcinoma of Thyroid Arising in Struma Ovarii (Malignant Struma Ovarii): Report of two cases and review of the literature — AMADOR GONZALEZ-ANGULO, RAYMOND H. KAUFMAN, C. DAVID BRAUNGARDT, FRANK C. CHAPMAN, *and* A. J. HINSHAW — 567
Abortion Anticipated by Simplified Smears — DANIEL J. MC SWEENEY — 577
Postpartum Adnexal Phlegmasia Cerulea Dolens with Adnexal Infarction — THOMAS C. MOORE *and* FRANCIS E. STOUT — 584

CONTENTS

Effect of ABO Incompatibility on RH Isoimmunization
WILLIAM L. KELLY *and* WARREN M. JACOBS 587
Intrapartum Rupture of Suppurative Myoma with Purulent Peritonitis: Report of a case
WALTER A. RUCH 593
Carcinosarcoma of the Uterus
IRWIN CHABON, RICHARD MANN, ALEXANDER SEDLIS, *and* ALLAN B. WEINGOLD 597
Significant Tissue Abnormalities Found Coincidental to Vaginal Hysterectomy and Vaginal Reconstructive Procedures
F. J. HOFMEISTER, R. C. WOLFGRAM, *and* W. R. SCHWARTZ 603
Adenoid Cystic Carcinoma of the Bartholin Gland: Review of the literature and report of a case
EDUARD EICHNER 608
Pregnancy Complicated by Invasive Pheochromocytoma and Neurofibromatosis: Report of a case
HANS E. GEISLER *and* FRANK P. LLOYD 614
Malignant Mixed Mesenchymal Tumor of the Uterine Tube: Report of a case
TIFFANY J. WILLIAMS *and* J. DONALD WOODRUFF 618
Vaginal Metastases Following Treatment of Endometrial Carcinoma
JOHN G. BOUTSELIS, JOHN C. ULLERY, *and* JAMES BAIR 622
Clinical Evaluation of Dysfunctional Labor ROBERT CHARLES KNAPP *and* JAMES C. WARENSKI 627
Primary Ovarian Pregnancy: Report of two cases
GEORGE D. MALKASIAN, JR., JOSEPH H. PRATT, *and* MALCOLM B. DOCKERTY 632
Endometrial Curettage in Diagnosis and Therapy BERNARD HARK *and* SHELDON C. SOMMERS 636
Inaugural Address: To Sow is to Reap EDWARD C. HUGHES 639
After Office Hours: The Post-Hope Syndrome ARTHUR BAPTISTI, JR. 646
Editorial 648

JUNE

Pathogenesis of Anatomic Changes in Experimental Toxemia of Pregnancy
DONALD G. MC KAY *and* VICTOR E. GOLDENBERG 651
Endocervical Polyps LEONARD A. AARO, LOREN J. JACOBSON, *and* EDWARD H. SOULE 659
Conception Control by Long-acting Progestogens: Preliminary Report IRVING SIEGEL 666
Malignant Teratoma of the Ovary: An analysis of 17 cases
JAMES L. BREEN *and* ROBERT D. NEUBECKER 669
Lymphangio-adenography as a Guide to Lymphadenectomy
HERVEY E. AVERETTE, JR., MANUEL I. VIAMONTE, JR., *and* JAMES H. FERGUSON 682
Thecosis: A Study of Diffuse Stromal Thecosis of the Ovary and Superficial Collagenization with Follicular Cysts (Stein-Leventhal Ovary) ROBERT FIENBERG 687
Eclampsia: A Long-Term Follow-up Study
C. I. BRYANS, JR., WESLEY L. SOUTHERLAND, *and* FREDERICK P. ZUSPAN 701
Effect of Synthetic Oxytocin on Plasma Nonesterified Fatty Acids, Triglycerides, and Blood Glucose RICHARD L. BURT, NORMAN H. LEAKE, *and* WARREN N. DANNENBURG 708
The Effect of Intranasal Oxytocin on Lactation LOWELL A. LUHMAN 713
The Relation of Hemoglobin Values to the Incidence and Survival of Premature Infants
CELSO C. STAPP 718
Evaluation of Metronidazole Therapy for *Trichomonas vaginalis* Vaginitis M. C. IGLOE 722
Destructive Obstetric Operations EDWARD O'NEILL 725
Primary Carcinoma of the Uterine Tube: Report of 12 new cases
FRANK R. HURLBUTT *and* H. BRISTOL NELSON 730
Paracervical and Uterosacral Block in Obstetrics—A Controlled, Double-blind Study
R. M. PITKIN *and* W. B. GODDARD 737
Face and Brow Presentations: A continuing study
LEWIS B. POSNER, EMANUEL J. RUBIN, *and* A. CHARLES POSNER 745
The Pattern of Postpartum Pain WILLIAM B. GODDARD *and* HUGH KEASLING 750
After office Hours: The Pregnant Uterus—External Trauma and its Consequences: Annotated Bibliography ALEXANDER A. LEVI 755
Editorial 759
Book Reviews 762
Indexes
Authors 765
Subjects and Titles 769

587
593
597
603
608
614
618
622
627
632
636
639
646
648
651
659
666
669
682
687
701
708
713
718
722
725
30
37
45
50
55
59
62
65
69